Dermatology Reports

Skin-limited Langerhans cell histiocytosis in an adult: a case report

Neringa Guobytė¹, Emilija Šerpytienė¹, Monika Macejevska^{1,2}, Milda Krivickaitė¹, Jūratė Grigaitienė^{1,2}

- 1- Vilnius University Hospital Santaros Klinikos, Center of Dermatovenereology,
- 2- Vilnius University Faculty of Medicine, Institute of Clinical Medicine, Clinic of Infectious Diseases and Dermatovenereology

Corresponding author:

Neringa Guobytė Vilnius University Hospital Santaros Klinikos, Center of Dermatovenereology J. Kairiūkščio 2, Vilnius, Lithuania Phone number +37062584969

Email: n.guobyte@gmail.com

Key words: Skin-limited, Langerhans cell histiocytosis, CD1a, S100, adult

Authors' contributions: Milda Krivickaitė had the conception of the work. Neringa Guobytė and Emilija Šerpytienė collected the data. Data analysis and interpretation were performed by Milda Krivickaitė, Monika Macejevska, Emilja Šerpytienė and Neringa Guobytė. Neringa Guobytė, Milda Krivickaitė, Monika Macejevska and Emilja Šerpytienė drafted the article. Jūratė Grigaitienė performed critical revision of the article. Final approval of the version to be published was given by Milda Krivickaitė, Monika Macejevska, Emilja Šerpytienė and Jūratė Grigaitienė.

The authors declare no conflict of interest.

This case was presented in 28th EADV Congress in Madrid, Spain, in 2019.

This article has been accepted for publication and undergone full peer review but has not been through the copyediting, typesetting, pagination and proofreading process, which may lead to differences between this version and the final one. Please cite this article as doi: 10.4081/dr.2021.9102

Abstract

Langerhans cell histiocytosis (LCH) is an idiopathic group of disorders characterized histologically by proliferation and infiltration of tissue by Langerhans cell-type histiocytes. This disease can affect various organs. Patients with single system lesion should be followed carefully. Detection of somatic BRAF-V600E mutation in circulating blood cells or in lesional biopsies has been associated with high-risk clinical characteristics. A 38-year old male presented to our Dermatology Centre with a 3 months history of small nodule on his right leg skin. Surgery to remove the lesion was performed. The diagnosis of skin-limited Langerhans cell histiocytosis was established. Due to possible systemic spread the patient was referred to a haematologist for further evaluation. Full body CT scan did not show any infiltrates in other organs. Bone marrow aspirate and biopsy was performed, no Langerhans cells were detected. Sometimes skin lesions may represent the most clinically evident manifestation of potentially life-threatening multisystem disease.

Introduction

Langerhans cell histocytosis (LCH) is a rare, idiopathic group of disorders of unknown etiology characterized histologically by infiltration and proliferation of various organs by Langerhans cell-type histocytes which are S100 and CD1a positive (1,2). LCH is diagnosed in all age groups, most commonly in young children with a peak incidence during first 4 years of life and is rarely seen in the adult population (3).

We present a rare case of skin-limited Langerhans cell histiocytosis in an adult male patient.

Case report

A 38-year old male presented to our Dermatovenereology Centre with a 3 months history of nodule on his right lower leg. No pain, itching or other complaints were reported. A dermatological examination revealed 1.2 x 0.6 cm solitary, firm, cyanotic, ulcerating nodule on the posterior side of his right shin (Fig. 1).

Figure 1. Solitary, firm, cyanotic, nodule with central ulceration on the posterior side of patient's right shin

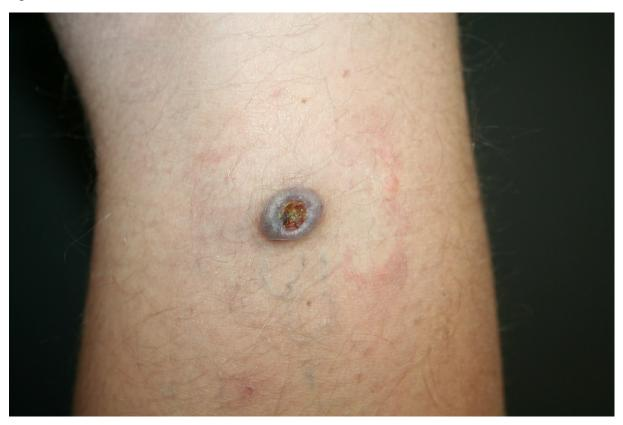

General physical examination was unremarkable. No lymphadenopathy nor any systemic symptoms were observed. Routine laboratory blood and urine tests, blood chemistry tests and chest x-ray were normal. The lesion was excised. Histological examination of the skin lesion showed infiltration in the papillary and reticular dermis consisting of medium-sized and large mononuclear cells with eosinophilic cytoplasm and kidney-shaped nuclei (Fig. 2. a). The imunohistochemical examination revealed positive staining for S100 protein, CD1a and langerin. (Fig. 2. b, c, d).

Figure 2. Histological and immunohistochemical examination. a) medium-sized and large mononuclear cells with eosinophilic cytoplasm and kidney-shaped nuclei infiltration in dermis; b) positive staining for S100 protein; c) positive staining for CD1a; d) positive staining for langerin

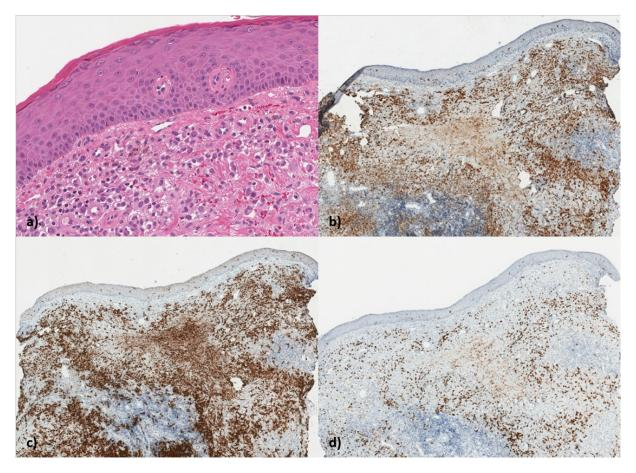

Due to a possible systemic spread of the disease the patient was referred to a haematologist for a further evaluation. Abdominal ultrasound showed no specific changes. Full body CT scan did not show any suspicious infiltrates in other organs. Bone marrow aspirate and biopsy was performed - no Langerhans cells were detected. The diagnosis of skin-limited Langerhans cell histiocytosis was established based on the histopathological and immunohistochemistry results. No additional treatment was prescribed as no new skin or systemic symptoms developed. Further follow-up of the patient is ongoing.

Discussion

Langerhans cell histiocytosis is a rare disorder of abnormal proliferation of bone marrow-derived histiocytes with the incidence of one to two cases per million in adults. The true incidence might be underestimated since its high rate of misdiagnosis and cases of spontaneous resolution of the lesions. Usually LCH patients are males (3,4).

According to the Writing Group of the Histiocyte Society, 3 stages of LCH are described: single system disease, multisystem disease and multisystem disease with evidence of organ dysfunction (5). Etiology of LCH is not clear. The occurrence and development of this disease is related to

chromosomal instability and gene mutation. Tissue cells have the feature of clonal proliferation, which aims that the initial lesion of the disease is tumor (6). Some authors describe association with neoplasia, immunostimulation and dendritic cell disorders, viral infection (7,8). Detection of somatic BRAF-V600E mutation in circulating blood cells or in lesional biopsies has been associated with high-risk clinical characteristics (9).

The disease can affect various organs: skin, lymph nodes, bone marrow, lungs, thymus, liver, spleen. In approximately half of patients the disease is limited to one organ, while the others present with multisystem disease that predicts increased mortality. The clinical manifestation depends on the age of onset, the proliferation rate of Langerhans cells and the affected tissues and organs. Skin-limited lesions may be present in about 4.4% - 7.1% of all LCH cases. Generally it appears as a single or generalized pinkish or reddish-brown papules, plaques, nodules that may become crusted and infected. In some cases patients have seborrheic dermatitis-like rashes. Most predominant lesion sites are scalp, torso, flexural and intertriginous area, external genitalia, perianal area, and glabrous skin. Also, it may manifest as ulcers, scabby plaque and granuloma at groin, armpit or other frictional area as well (10). The differential diagnosis includes eczema, seborrheic dermatitis, psoriasis, Candida infection, lichen planus, vasculitis, cutaneous lymphoma, malignant histiocytosis, sarcoidosis, cutaneous involvement of Erdheim-Chester disease (11,12).

The diagnosis of LCH is based on clinical manifestation, histopathology and immunohistochemistry. The main histological finding is the presence of the characteristic Langerhans-like cells with "coffee bean" or "kidney" shaped nuclei. On immunohistochemistry a proliferation of CD1a and S100 protein positive cells is seen. Langerin (CD207) - new monoclonal antibody, shows higher specificity in Langerhans cells than CD1a, which is also a marker for T cells and dendritic cells. These markers together confirm diagnosis of LCH, they were all detected in our case. In comparison with non-Langerhans cell histocytosis cases, LCH might be immunohistochemically positive for CD68 and sometimes is found. However, this marker is additional, but not specific finding in LCH (13,14).

Patients with single system lesions or skin-limited LCH should be followed carefully. A detailed examination should be performed since there is a significant risk of disease spread to other organs. Specific treatment should be administered according to the form of the systematic disease, dysfunction of the affected organs and the age of the patient. For patients with single system LCH, the choice of therapy is generally based upon the site of involvement and number of the lesions. No standard of care exists for the therapy of skin-limited LCH. Various treatment options are described including surgery, radiotherapy, topical corticosteroids, thalidomide, isotretinoin, PUVA and combination therapy (15,16). As treatment with topical corticosteroids was ineffective in our case, surgery to remove the lesion was performed.

The prognosis of LCH depends on the age of onset and the number of affected organs. The prognosis is good when disease is only skin or bone limited, however it gets worse when more organs are affected and there is bad response to primary early treatment. Although adult LCH normally has a good prognosis, further follow-up of the patient is recommended. Nevertheless, patients younger than 2 years old or with multiple system involvement have high mortality rate, ranging up to 66% (17).

Conclusion

Langerhans cell histiocytosis is a rare histiocytic disorder that may be seen in all age groups, but is most common in children. Although skin-limited disease can resolve spontaneously, sometimes skin lesions may represent the most clinically evident manifestation of potentially life-threatening multisystem disease. Close observation is an option for patients with skin-only LCH.

References

- 1. Larralde M, Rositto A, Giardelli M, et al. Congenital self-healing Langerhans cell histiocytosis: the need for a long term follow-up. Int J Dermatol. 2003;42:245-6.
- 2. Walia M, Paul P, Mishra S, Mehta R. Congenital Langerhans cell histiocytosis: the self-healing variety. J Pediatr Hematol Oncol. 2004;26:398-402.
- 3. Lian C, Lu Y, Shen S. Langerhans cell histiocytosis in adults: A case report and review of the literature. Oncotarget. 2016;7:18678–83.
- 4. Rosso DA, Karis J, Braier JL, et al. Elevated serum levels of the decoy receptor osteoprotegerin in children with langerhans cell histiocytosis. Pediatr Res. 2006;59:281–286.
- 5. Chu AC, D'Angio GJ, Favara B, et al. Histiocytosis syndromes in children. Lancet 1987; i: 208–9.
- 6. Campanati A, Simonetti O, Marconi B, et al. Purely cutaneous Langerhans' cell histiocytosis in an adult woman. Acta Derm Venereol. 2009;89:299–301.
- 7. Brazzola P, Schiller P, Kühne T. Congenital self-healing langerhans cell histiocytosis with atrophic recovery of the skin: clinical correlation of an immunologic phenomenon. J Pediatr Hematol Oncol. 2003;25:270-3.
- 8. Shimakage M, Sasagawa T, Kimura M, et al. Exp ression of Epstein-Barr virus in Langerhans' cell histiocytosis [J]. Hum Pathol. 2004;35:862–868.
- 9. Simko S, Garmezy B, Abhyankar H, et al. Differentiating skin-limited and multisystem Langerhans cell histiocytosis. J Pediatr. 2014;165(5):990-996.
- 10. Aydogan K, Tunali S, Koran KS, et al. Adult-onset Langerhans cell histiocytosis confined to the skin. J Eur Acad Dermatol Venereol. 2006;20:890–2. [PubMed: 16898928]
- 11. Michael G, Maurizio A, Diego C, et al. Management of adult patients with Langerhans cell histiocytosis: Recommendations from an expert panel on behalf of Euro-Histio-Net. Orphanet J Rare Dis. 2013;8:72. [PMCID: PMC3667012] [PubMed: 23672541]
- 12. Li Z, Yanqiu L, Yan W, et al. Two case report studies of Langerhans cell histiocytosis with an analysis of 918 patients of Langerhans cell histiocytosis in literatures published in China. Int J Dermatol. 2010;49:1169–74. [PubMed: 20883405]
- 13. Rasool S, Johnston GA, Bamford M. A cutaneous presentation of a rare condition. Clin Exp Derm. 2014;39:248–9. [PubMed: 24313912]

- 14. Kang S, Amagai M, Bruckner AL, et al. Fitzpatrick's dermatology. 9th ed. New York, NY: McGraw-Hill; 2019. pp 2018-2029.
- 15. Kwinter J, De Koven J. Generalized eruptive histiocytoma treated with isotretinoin. J Cutan Med Surg. 2009;13:146–150.
- 16. Hao Chen, Yanning Xue, Changchun Xu, et al. Adult Langerhans' cell histiocytosis with perianal lesion as the first manifestation. Journal of Clinical Dermatology. 2012;41:22–24.
- 17. Gadner H, Grois N, Arico M, et al. A randomized trial of treatment for multisystem Langerhans' cell histiocytosis. J Pediatr. 2001;138:728–34. Erratum in: J Pediatr 2001;139:17