

Dermatology Reports

https://www.pagepress.org/journals/index.php/dr/index

eISSN 2036-7406







Publisher's Disclaimer. E-publishing ahead of print is increasingly important for the rapid dissemination of science. **Dermatology Reports** is, therefore, E-publishing PDF files of an early version of manuscripts that undergone a regular peer review and have been accepted for publication, but have not been through the copyediting, typesetting, pagination and proofreading processes, which may lead to differences between this version and the final one. The final version of the manuscript will then appear on a regular issue of the journal. E-publishing of this PDF file has been approved by the authors.

Please cite this article as: David F, Trigo AC, Ribeiro J, Cancela J. Heparin-induced thrombocytopenia: a rare presentation with skin necrosis. Dermatol Rep 2023 [Epub Ahead of Print] doi: 10.4081/dr.2023.9855

© the Author(s), 2023 *Licensee* <u>PAGEPress</u>, Italy

Submitted: 19/09/2023 - Accepted 05/10/2023

Note: The publisher is not responsible for the content or functionality of any supporting information supplied by the authors. Any queries should be directed to the corresponding author for the article.

All claims expressed in this article are solely those of the authors and do not necessarily represent those of their affiliated organizations, or those of the publisher, the editors and the reviewers. Any product that may be evaluated in this article or claim that may be made by its manufacturer is not guaranteed or endorsed by the publisher.

Heparin-induced thrombocytopenia: a rare presentation with skin necrosis

Filipa David, Ana Catarina Trigo, José Ribeiro, Joana Cancela

Internal Medicine Service, Medical Department, Hospital Pedro Hispano, Matosinhos, Portugal

Correspondence: Filipa David, Internal Medicine Service, Medical Department, Hospital Pedro

Hispano, Matosinhos, Portugal.

Te.: +351.916545132.

E-mail: filipa.david@ulsm.min-saude.pt

Key words: heparin; thrombocytopenia; thrombosis; skin necrosis.

Contributions: FD, JC, JR, follow-up of the patient during hospitalization; FD, drafting of the manuscript; ACT, initial assessment of the necrotic lesion, interpretation of laboratory analysis, and contribution to the final diagnostic; JR, acquisition of images from the patient, and critical revision of the manuscript for important intellectual content; JC, critical revision of the manuscript. All the authors approved the final version to be published.

Conflict of interest: the authors declare no potential conflict of interest.

Funding: none.

Consent for publication: written informed consent was obtained from the patient.

Abstract

Heparin-induced thrombocytopenia is the most clinically relevant non-haemorrhagic complication of heparin and is characterised by the presence of anti-PF4/heparin-IgG antibodies. The circulating PF4/heparin-IgG immune complex binds to platelets via their FcyIIa receptors, activating them and promoting their aggregation, with consequent platelet consumption, thrombocytopenia and thrombotic phenomena. Despite thrombocytopenia, this condition is not typically associated with bleeding complications. Instead, thrombosis is the most serious complication of Heparin-induced thrombocytopenia, contributing to increased morbidity and mortality. Thrombotic events can be venous and arterial, such as deep vein thrombosis, pulmonary embolism, myocardial infarction, and thrombotic stroke. Skin necrosis at the site of heparin injections is a rare but well-described manifestation of Heparin-induced thrombocytopenia. We report a case of Heparin-induced thrombocytopenia presented as skin necrosis, highlighting the importance of recognising this potentially fatal condition and the need for an immediate cessation of all sources of heparin and its replacement by other anticoagulants.

Introduction

Heparin has been widely used in medical practice for prophylaxis and treatment of thromboembolic diseases. Heparin-induced thrombocytopenia (HIT) is the most clinically relevant non-haemorrhagic complication of heparin, with an estimated incidence of about 0.1% to 5% in exposed patients. Despite the complex pathophysiology, HIT has an immunological mechanism caused by circulating antibodies directed to complexes of heparin and platelet factor 4 (PF4). In a minority of patients, these circulating anti-PF4/heparin-IgG antibodies lead to clinically relevant thrombotic and potentially fatal events. Thrombosis can be both venous (the most common) and arterial and include conditions such as deep vein thrombosis, pulmonary embolism, myocardial infarction, thrombotic stroke and limb artery occlusion. Thrombocytopenia is often present and can be manifested as an absolute drop in platelet count or a 30% to 50% relative decline in baseline platelet count and is not typically associated with bleeding complications. ^{2,3}

Recognising this pathology is very important because when there is an early suspicion, we can positively change its prognosis, interrupting the harmful agent and reversing the pro-thrombotic state. As we can see in our case report, the necrotic skin lesion represents an atypical but well-described presentation of this rare disease and is therefore easily misdiagnosed, exposing the patient to a high and avoidable thrombotic risk.

Case report

A 70-year-old woman with a history of multiple vascular risk factors (hypertension, type 2 diabetes mellitus, dyslipidaemia) and chronic obstructive pulmonary disease (COPD) was admitted to our hospital's intensive care unit after cardiac arrest due to cardiac arrhythmia, namely complete atrioventricular block, with pacemaker implantation. There was a rapid cardiac recovery with resolution of cardiac electrical activity, and occlusive coronary disease was ruled out with cardiac catheterisation, with serial echocardiographic evolution in favour of Takotsubo cardiomyopathy. On the 8th day of her hospitalisation, she was transferred to the general ward, where she received medical care following the diagnosis of acute exacerbation of her COPD. With no history of hospitalisations or exposure to any form of heparin product, the patient had received prophylactic enoxaparin (40 mg once daily) since admission to the hospital, and on day 11, she reported abdominal pain at the enoxaparin injection site. An elongated and painful necrotic lesion measuring 2x4cm (Figure 1) with perilesional erythema in the right iliac fossa of the abdominal wall was documented. On the day of detection of the skin necrosis lesion, the platelet count was 404 x10³/ μL and, in retrospective analysis, an initial drop in platelet count of more than 50% had occurred (Figure 2), with thrombocytopenia (the platelet count on admission was 350 x10³/ µL and a minimum value of 147 x10³/ µL was objectified on day 4 of prophylactic enoxaparin). Given the characteristics of the lesion, the time of presentation (11th day of prophylactic enoxaparin), as well as the described platelet variation profile, skin necrosis as a presentation of HIT was suspected and laboratory analyses were performed, with anti-PF4/heparin antibodies detectable by immunoassay. No other thrombotic manifestations of HIT were observed. Other possible aetiologies were reviewed. There was no history of recent subcutaneous or intramuscular drug administration, other than enoxaparin, or a traumatic context. No clinical evidence of other thrombotic phenomena, and no clinical or analytical clue supporting the hypothesis of cutaneous manifestation secondary to autoimmune or haematological diseases. Furthermore, no inflammatory syndrome or appearance of the lesion were in favour of a necrotic cutaneous infection. As soon as the diagnosis of HIT was suspected, enoxaparin was replaced by rivaroxaban 15 mg twice daily. At the same time, topical treatment was performed at the site of the lesion with fusidic acid. No surgical debridement of necrotic tissue was performed. The skin necrosis progressively improved with complete recovery during her hospitalisation, and she was discharged with the recommendation to complete 3 months of anticoagulation with rivaroxaban. At the time of writing this report, the patient had already suspended anticoagulation more than 1 year before and remained asymptomatic, with no skin sequelae from this event or late thrombotic manifestations recorded.

Discussion

The pathophysiology of HIT, as mentioned before, begins with heparin administration and subsequent release of platelet factor 4 (PF4), a cationic protein stored in platelet alpha granules, into circulation. In the bloodstream, PF4 interacts with negatively charged glycosaminoglycans, namely heparin, in endothelial cells, allowing the formation of PF4/heparin immunogenic complexes and leading to the generation of PF4/heparin antibodies. The circulating PF4/heparin-IgG immune complexes then bind platelets via FcyIIa receptors causing their activation with consequent release of prothrombotic platelet-derived microparticles and promoting their aggregation. This process eventually leads to thrombotic phenomena with platelet consumption and thrombocytopenia, which clinically defines HIT. 1.2.3 Different heparins have different affinities for PF4, resulting in different ratios of PF4/heparin complex formation and different incidences of HIT. 1 Unfractionated heparins (UFH) bind PF4 more strongly than low molecular weight heparins (LMWH), which explains why UFH is associated with a higher incidence of HIT and why LMWH are now preferred for thromboprophylaxis. 1.2 Despite this, IgG antibodies develop in patients receiving UFH often cross-react with LMWH and vice versa. 1

Skin necrosis at the site of heparin injections is a rare but well-described condition, classically associated with HIT-positive antibodies and thrombocytopenia.⁴⁻¹⁰ It is a manifestation of HIT, but other mechanisms, including allergic reactions and local trauma, may also be involved.⁴ It typically occurs at injection sites, however, distant sites have been infrequently reported.^{4,5} The size of necrotic areas varies, but is usually small and circumscribed, with a maximum diameter of a few centimetres. The onset of heparin-induced skin necrosis is also variable, with reported cases developing between 1 and 17 days after heparin exposure, as occurred with our patient.⁴

HIT's diagnosis is made by integrating clinical features and laboratory detection of anti-PF4/heparin IgG antibodies. 1,2,3 The "4T" scoring system can be used to identify patients at high, intermediate or low risk of developing HIT. 1,2 Retrospectively, our patient had a platelet count drop of >50% with a nadir of $\geq 20 \text{ x} 10^3 / \mu\text{L}$ (2 points on the "4T's" scoring system), four days after heparin exposure, with no known past exposure (0 points). No other apparent cause of thrombocytopenia was recognised (2 points), and a well-circumscribed skin necrosis lesion was present (2 points). A score of 6 points predicted a high probability of a HIT diagnosis.

Laboratory detection of anti-PF4/heparin IgG antibodies includes both immunoassays (which detect the presence of anti-PF4/heparin antibodies, but not their ability to bind and activate platelets) and functional assays (which assess the ability of anti-PF4/heparin antibodies to bind and activate platelets and thus cause the clinical HIT syndrome).^{2,3} Only the former was available in our hospital laboratory. Based on the 4T score and the positive immunoassay, we assumed the diagnosis of HIT presented as skin necrosis. On the day the skin necrosis was detected, the patient presented with thrombocytosis.

We believe that the initial drop in platelet count was followed by a progressive elevation due to concomitant exacerbation of her COPD.

HIT treatment includes immediate cessation of all heparin formulations, which is insufficient to stop current thrombotic events or prevent future ones. As this entity provides a pro-thrombotic state, even in the absence of thrombotic manifestations, alternative anticoagulation should be given using parenteral anticoagulants (such as argatroban, bivalirudin, danaparoid and fondaparinux) or direct oral anticoagulants (such as rivaroxaban, apixaban, edoxaban and dabigatran). As vitamin K antagonists can lead to a reduction in protein C, they should be avoided initially as they may worsen thrombosis. We immediately stopped enoxaparin administration and started anticoagulant treatment with rivaroxaban. Anticoagulation duration after an episode of HIT has not been defined in any prospective study, but some guidelines recommend a therapeutic anticoagulation dose of 4 weeks in patients with isolated HIT and 3 months for patients with HIT with thrombosis. 3,12

Conclusions

Heparin is an anticoagulant widely used in medical practice and HIT is the most relevant adverse reaction due to the high risk of life-threatening thrombotic manifestations. Heparin injection site necrosis is a rare thrombotic complication of this condition. The "4T's" scoring system can help identify the likelihood of HIT, and laboratory studies can confirm the diagnosis. The authors would like to alert healthcare providers to this rare presentation as a possibility of HIT, since its recognition requires exclusion or even early detection of other thrombotic and potentially fatal events and demands immediate therapeutic measures, including prompt discontinuation of all sources of heparin and initiation of other types of anticoagulation.

References

- 1. Ahmed I, Majeed A, Powell R. Heparin induced thrombocytopenia: diagnosis and management update. Postgrad Med J. 2007;83(983):575–82.
- 2. Hogan M, Berger J. Heparin-induced thrombocytopenia (HIT): review of incidence, diagnosis, and management. Vascular Medicine. 2020;25(2):160-73.
- 3. Arepally G. Heparin-induced thrombocytopenia. Blood. 2017;129(21):2864-72.
- 4. Handschin A, Trentz O, Kock H, et al. Low molecular weight heparin-induced skin necrosis- a systemic review. Langenbecks Arch Surg. 2005;390:249-54.
- 5. Tietge U, Schmidt H, Jäckel C, et al. LMWH-induced skin necrosis occurring distant from injection sites and without thrombopenia. J Intern Med. 1998;243:313–15.

- 6. White P, Sadd J, Nensel R. Thrombotic complications of heparin therapy: including six cases of heparin--induced skin necrosis. Ann Surg. 1979;190(5):595-608.
- 7. Warkentin T. Heparin-induced skin lesions. Br J Haematol. 1996;92(2):494-97.
- 8. Warkentin T, Roberts R, Hirsh J, et al. Heparin-induced skin lesions and other unusual sequelae of the heparin-induced thrombocytopenia syndrome: a nested cohort study. Chest. 2005;127(5):1857-61.
- 9. Katsourakis A, Noussios G, Kapoutsis G, et al. Low molecular weight heparin-induced skin necrosis: a case report. Case Rep Med. 2011;2011:857391.
- 10. Bertrand P, Perbet S, Sapin A, et al. Heparin-induced skin necrosis: HIT-2 without thrombocytopenia. Intensive Care Med. 2011;37:172–73.
- 11. Warkentin T, Pai M, Linkins L. Direct oral anticoagulants for treatment of HIT: update of Hamilton experience and literature review. Blood. 2017;130(9):1104-113.
- 12. Cuker A, Arepally G, Chong B, et al. American Society of Hematology 2018 guidelines for management of venous thromboembolism: heparin-induced thrombocytopenia. Blood Advances. 2018;2(22):3360-92.

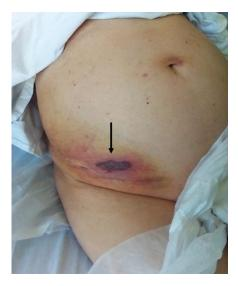

Figure 1. Painful necrotic lesion (arrow) with perilesional erythema in the right iliac fossa of the abdominal wall.

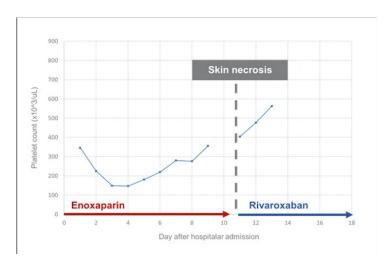

Figure 2. Temporal correlation between enoxaparin and platelet count during hospitalization.