

Dermatology Reports

https://www.pagepress.org/journals/index.php/dr/index

eISSN 2036-7406







Publisher's Disclaimer. E-publishing ahead of print is increasingly important for the rapid dissemination of science. **Dermatology Reports** is, therefore, E-publishing PDF files of an early version of manuscripts that undergone a regular peer review and have been accepted for publication, but have not been through the copyediting, typesetting, pagination and proofreading processes, which may lead to differences between this version and the final one. The final version of the manuscript will then appear on a regular issue of the journal. E-publishing of this PDF file has been approved by the authors.

Please cite this article as: Cucchiara AL, Sonego B, Sola S, Massone C. Giant clear cell acanthoma: a case report and a review of the literature. Dermatol Rep 2024 [Epub Ahead of Print] doi: 10.4081/dr.2024.9931

6 © the Author(s), 2024 Licensee PAGEPress, Italy

Submitted: 10/01/2024 - Accepted 04/02/2024

Note: The publisher is not responsible for the content or functionality of any supporting information supplied by the authors. Any queries should be directed to the corresponding author for the article.

All claims expressed in this article are solely those of the authors and do not necessarily represent those of their affiliated organizations, or those of the publisher, the editors and the reviewers. Any product that may be evaluated in this article or claim that may be made by its manufacturer is not guaranteed or endorsed by the publisher.

Giant clear cell acanthoma: a case report and a review of the literature

Antonio Luca Cucchiara, ¹ Benedetta Sonego, ¹ Simona Sola, ² Cesare Massone³

¹Dermatology Clinic of Trieste, Maggiore Hospital, University of Trieste; ²Surgical Pathology,

Galliera Hospital, Genoa; ³Dermatology Unit & Scientific Directorate, Galliera Hospital, Genoa, Italy

Correspondence: Cesare Massone, Dermatology Unit & Scientific Directorate, Galliera Hospital

Via Volta 6, 16128, Genoa, Italy.

Tel.: +39.0105634271.

E-mail: cesare.massone@galliera.it

Key words: giant clear cell acanthoma; multiple lesions; dermoscopy; histopathology.

Acknowledgments: informed consensus was signed by the patient for the acquisition of photographic

material and publication of medical data

Contributions: ALC, draft the paper; BS, helped to write the work; SS, took care of the

histopathology; CM, supervised the work. All the authors provided a substantial intellectual

contribution to the manuscript, read and approved the final version to be published.

Conflict of interest: the authors declare no potential conflict of interest.

Funding: none.

Abstract

Clear cell acanthoma (CCA) is an uncommon benign epidermal tumor of unknown origin and etiology. It is often solitary, and the presence of multiple CCAs in the same individual is rare. Typically, it presents as a slowly growing plaque or nodule located on the legs with a peripheral scaling collarette. Diagnosis is primarily based on clinical and histopathological findings, with dermoscopy enhancing diagnostic accuracy. The differential diagnosis includes various skin tumors and inflammatory dermatoses. The preferred treatment is surgical excision, as these lesions do not regress spontaneously. We describe a case of a large CCA on the right thigh associated with multiple small nodular lesions scattered across the legs.

Introduction

Clear cell acanthoma (CCA), also known as "Degos acanthoma" or "pale acanthoma", was first described by Degos in 1962 as a benign epidermal tumor.¹

CCA usually affects people aged 50-70 years without gender predilection and it is characterized by a marked variability of the morphological findings.² Usually, it appears as a slowly growing plaque or nodule, sharply demarcated and slightly elevated, from 3 to 20 mm in diameter. Color of CCA can varies from pink to brown but is commonly red and shiny. At the periphery of the lesion may be observed a wafer-like crusty scale and/or a serous exudate; the surface can be smooth. Frequently asymptomatic and solitary, it is typically located on the legs although all part of the body can be affected. Presence of multiple CCA in the same individual is rare. Interestingly, there are several variants of CAA including giant, polypoid, pigmented and eruptive.³

Even though CCA has a non-specific clinical appearance, it has a relatively specific and easy to recognize dermoscopic finding called "string of pearls", referring to dotted vessels that are arranged in a linear or serpiginous pattern.^{4,5} The linear formations tend to coalesce into a reticular pattern, covering whole or part of the lesion. Dermoscopy may show also pale pink background, shiny white lines, glomerular vessels, collarette of translucent scale around the periphery of the lesion, haemorrhagic areas, orange crusts.⁶

Histology of CCA is very characteristic and shows marked acanthotic epidermis with clear and glycogen-containing epidermal cells with positivity for periodic-acid–Schiff. Parakeratosis, neutrophilic exocytosis with microabscesses, and dilated blood vessels in the upper dermis may be present. The phosphorylase enzyme (that is necessary for degradation of glycogen) is absent in the keratinocytes within the CCA lesion. Electron microscopy studies revealed glycogen granules in the cytoplasm of the keratinocytes.

Clinical differential diagnosis of CCA includes basal cell or squamous cell carcinoma, Kaposi's sarcoma, clear cell hidradenoma, metastasis, angioma, pyogenic granuloma, eccrine poroma, seborrheic keratosis, histiocytoma and amelanotic melanoma. Dermoscopic differential diagnoses include irritated seborrheic keratose, basal-cell carcinoma, Bowen's disease, squamous-cell carcinoma, keratoacanthoma, amelanotic melanoma and nodular melanoma.

Preferred treatments are traditional surgical excision, curettage, cryotherapy or carbon dioxide laser, which is particularly indicated for large and multiple lesions. Number of treatments depends on the size and number of the lesions and the technique used. There are only a few reported cases of recurrence after excision.

We described a patient with multiple CCA presenting also giant lesions.

Case report

A 78-year-old Caucasian man presented with multiple small exophytic nodular lesions on both thighs and legs and also an exophytic, sharply demarcated, asymptomatic, ulcerated, red nodule (40x35 mm) on the right thigh (*Figure 1 A-C*). The lesions appeared ten years before and were slowly growing in dimension and increasing in number. The patient was taking Olmesartan and Amlodipine for blood hypertension; at physical examination no gross alterations were recorded.

Dermatoscopic examination of the nodule showed dotted vessels following a linear distribution form and an overall reticular appearance (*Figure 2A*); all the lesions showed common findings, namely-pinky background with glomerular and punctiform vessels with a "pearl necklace" distribution (*Figure 2A-F*).

Clinical differential diagnoses of the larger lesion included basal cell or squamous cell carcinoma, Kaposi's sarcoma, clear cell hidradenoma, metastasis, angioma, pyogenic granuloma, eccrine poroma, seborrheic keratosis, histiocytoma and amelanotic melanoma; dermoscopic differential diagnoses included irritated seborrheic keratose, basal-cell carcinoma, Bowen's disease, squamous-cell carcinoma, keratoacanthoma, amelanotic melanoma and nodular melanoma.

The large lesion on thigh was excised, multiple shave biopsies were performed on ten other lesions. In all specimens, histology showed a marked hyperplastic irregular (partly ulcerated) epidermis with clear and glycogen-containing epidermal cells, strongly PAS positive; in the superficial dermis dilated vessels and a mild lympho-hystiocitic infiltrate were present (*Figure 3*). For all biopsies the clinical and dermoscopic diagnosis of CCA was confirmed. About dermoscopic-pathologic correlation, the 'string of pearls' corresponds to the capillaries oriented perpendicular within the elongated dermal papillae.

Discussion and Conclusions

In 1966 Duperrat et al. reported giant variety of CCA (45×40x5 mm) located on the leg. ¹⁰ Since then, the "giant" variant has been considered any CCA greater than 30 to 40 mm. The largest lesion was described by Grossin et al., who reported a 70 mm locally infiltrating clear cell acanthoma on the external side of the left knee in a 90 years-old man. ¹¹ There are few reports of giant CCA in literature, which have been reported especially on the leg, mostly regarded elderly patients (*Table 1*).

Roytman et al. described an 83 years-old man who had for 35 years an asymptomatic lesion on the posterior lower leg. The patient suffered from mild type 2 diabetes mellitus and varicose veins of the right leg. He reported a slow growth of the lesion, especially in the last years. Physical examination revealed a 50x50x6 mm round exophytic, brown-gray lesion, with slightly papillomatous surface covered by a serous crust, without scale or red puncta. The entire lesion was removed by shave excision and the histological examination confirmed diagnosis of CCA.¹²

Arida et al. described a 73-year-old Caucasian man who presented from several years an asymptomatic 4 cm strawberry-like, red-purple plaque on his right ankle, with a fine collarette of scale. He denied personal of familiar history of melanoma. On dermoscopy, a red/purple-colored lesion with curved white lines and-dot vessels distributed in a serpiginous pattern was described. A biopsy was performed and histopathological examination confirmed the diagnosis of CCA. The lesion was treated with cryotherapy and curettage. ¹³

Su et al. described an 81-year-old woman with itchy papules and nodules on both lower extremities, first appeared on the right calf about several years ago. The larger nodule was (40 mm×30 mm) red, sharply demarcated and surrounded by smaller similar lesions. Symptoms were itching and bleeding. There was no history of similar lesions among her family members. Three biopsies of lesion of both legs were performed confirming the diagnosis of CCA. The lesion was treated with cryotherapy. Cavicchini et al. described a 50-year-old patient, affected by severe psoriasis since the age of 16, treated with infiximab 5 mg/Kg every 8 weeks. Five years after the beginning of this therapy, he presented on the leg a red, dome-shaped plaque of 40 mm diameter, with a peripheral collarette of thin scales. On dermoscopy vessels in a string-like pattern, peripheral white scales mixed with small blood crusts were observed. Other dermoscopic findings were hairpin vessels on the periphery surrounded by whitish haloes in a regular radial arrangement. The lesion was completely excised in the suspect of a CCA and the histological examination confirmed the diagnosis. 15

Ching-Chi Chi et al. described a 6-year-old girl who presented a 50x45x3 mm firm and erythematous plaque with thin crusts on her right leg, which appeared after a trauma 1 month before. An incisional skin biopsy was performed and confirmed the diagnosis of CCA, treated with a Carbon Dioxide Laser. ¹⁶

Giant CCA in different location have also been described. Langtry et al. described the lesion (40x40mm) on the buttock of an 87-year-old woman. Also Murphy described a lesion (60x40 x20 mm) on the buttock of 78 years old woman. Kim et al described lesion (20x32 mm) located on the perineum of a 14-year-old girl. These lesions presented a color from pink to red, a velvety surface and sharply demarcated edges. In all these cases, a biopsy specimen revealed the diagnosis of CCA. In conclusion, giant CCA represent a rare observation. Dermoscopy may help in the differential diagnoses and correct management of small lesions, but larger ones need a proper surgical approach.

References

- 1) Degos R, Delort J, Civatte J, Poiares Baptista A. Epidermal tumor with an unusual appearance: clear cell acanthoma. Ann Dermatol Syphiligr (Paris) 1962; 89: 361–71.
- 2) Degos R, Civatte J. Clear-cell acanthoma. Experience of 8 years. Br J Dermatol 1970; 83: 248–54
- 3) Morrison LK, Duffey M, Janik M, Shamma HN. Clear cell acanthoma: Arare clinical diagnosis prior to biopsy. Int J Dermatol 2010;49:1008-11.
- 4) Blum A, Metzler G, Bauer J et al. The dermatoscopic pattern of clear-cell acanthoma resembles psoriasis vulgaris. Dermatology 2001; 203: 50–2.
- 5) Tiodorovic-Zivkovic D, Lallas A, Longo C, et al. Dermoscopy of clear cell acanthoma. J. Am. Acad. Dermatol. 2015;72:S47-9.
- 6) Lyons G, Chamberlain AJ, Kelly JW. Dermoscopic features of clear cell acanthoma: five new cases and a review of existing published cases. Australas. J. Dermatol. 2015;56:206-11.
- 7) Wang SH, Chi CC. Clear cell acanthoma occurring in a split-thickness skin graft. Plast Reconstr Surg 2005; 116:146e-9e.
- 8) Desmons F, Breuillard F, Thomas P et al. Multiple clear-cell acanthoma (Degos): histochemical and ultrastructural study of two cases. Int J Dermatol 1977; 16: 203–13.
- 9) Breer WA. Asymptomatic papule on the lower leg. Clearcell acanthoma. Arch Dermatol 1993; 129: 9–10.
- 10) Duperrat B, Vanbremeersch F, David V, et al. Giant form of the acanthoma of Degos. Bull. Soc. r. Dermatol. Syphiligr. 1966, 73, 884–886.
- 11) Grossin M, Mazer JM, Auffret N, et al. Formes rares de l'acanthome h cellules cfaires. Ann Dermatol Venereol 1983;110:721-2.
- 12) Roytman M, Frumkin A, Everett MA. Giant clear cell acanthoma. J Am Acad Dermatol 1987; 17: 513–4.

- 13) Arida M, English JC 3rd, Mully TW. Giant clear-cell acanthoma with keratoacanthoma-like changes: A case report. Dermatol. Online J. 2006, 12, 11.
- 14) Su O, Dizman D, Onsun N, et al. Multiple giant clear cell acanthomas. Indian J. Dermatol. Venereol. Leprol. 2016, 82, 218–221.
- 15) S. Cavicchini, G. Nazzaro, S. Marchetti. JEADV 2015, 29, 1641–1657.
- 16) Chi CC, Wang SH, Huang HS. Dermatol Surg 2005;31:1355-1358.
- 17) Langtry JA, Torras H, Palou J et al. Giant clear cell acanthoma in an atypical location. J Am Acad Dermatol 1989 21: 313–5.
- 18) Murphy R, Kesseler ME, Slater DN, 2000 British Association of Dermatologists, British Journal of Dermatology, 143, 1114-1115.
- 19) Kim DH, Kim CW, Kang SJ, Kim TY. A case of clear cell acanthoma presenting as nipple eczema. Br J Dermatol 1999; 141: 950–1.

Figure legends

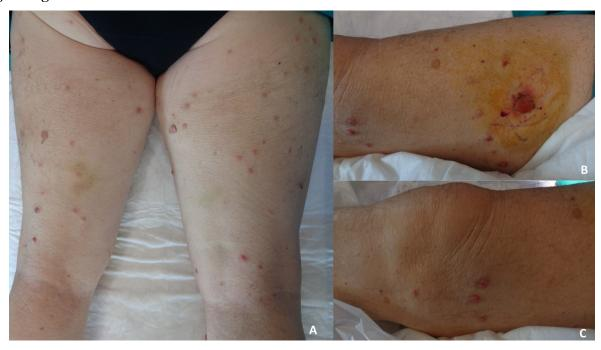

Figure 1. A) multiple small nodular lesions on both thighs and legs; B) an exophytic, sharply demarcated, asymptomatic, ulcerated, red nodule (40x35 mm) on the right thigh; C) multiple small exophitic nodules on the left knee.

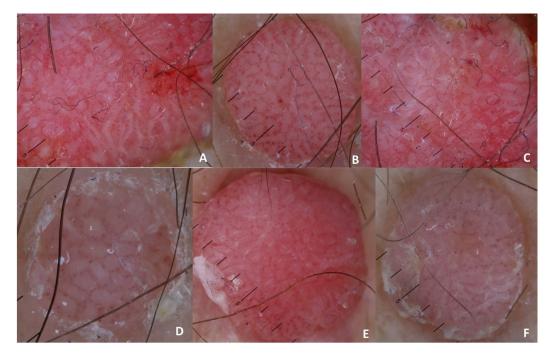

Figure 2. A) Dermatoscopic examination of the large nodule showed dotted vessels following a linear distribution form and an overall reticular appearance; A-F) all the lesions showed common findings, namely-pinky background with glomerular and punctiform vessels with a "string of pearl" pattern.

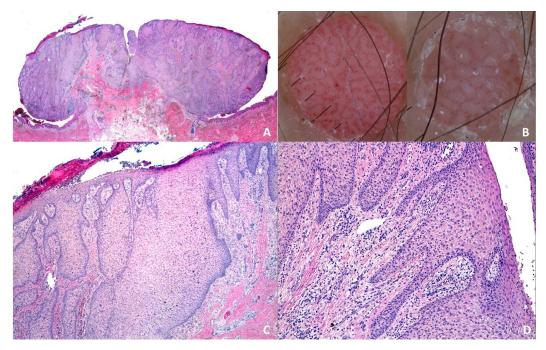

Figure 3. A-C-D) hyperplastic irregular epidermis with clear and glycogen-containing epidermal cells and positive PAS; dilated vessels and a mild lympho-hysticcitic infiltrate in the superficial dermis. (H&E; original magnification A:20x; B) 100x; C: 200x); B: dermoscopy of CCA showing "string of pearl" pattern.

Table 1. Overview of giant clear cell acanthoma described in literature.

Case	Sex/age	Diagnosis	Localization	Clinical features	Dermoscopy	Histologic features	Treatment	Autorhs
1	?	Giant clear cell acanthoma with ?	Leg	Lesion of 45×40x5 mm	Not described	?	?	Duperrat et al.
2	Female/90	Giant clear cell acanthoma with ?	Left knee	Lesion of 70 mm locally infiltrating	Not described	?	?	Grossin et al.
3	Male/83	Giant clear cell acanthoma with incisional skin biopsy	Right lower leg	50x50x6 mm round esophytic, brown-gray lesion	Not described	The epithelium was spongiotic. Neutrophils Periodic acid- Schiff positive granules	Shave excison	Roytman et al.
4	Male/73	Giant clear cell acanthoma with incisional skin biopsy	Right ankle	Plaque of 4 cm in diameter, colored red and purple	Red/purple lesion with curved white lines and with dot vessels in a serpiginous ("string of pearls") pattern	Acanthotic epidermis full of glycogen in cytoplasm, positive to periodic-acid-Schiff staining	cryotherapy and curettage	Arida et al.
5	Female/81	Giant clear cell acanthoma with incisional skin biopsy	Right calf	40 mm × 30 mm, red, sharply nodule with satellite papulo- nodules on right calf	Not described	Epidermal acanthosis cells containing intracytoplasmic glycogen. Periodic-acid–Schiff staining was positive	Cryotherapy	Su et al.
6	Male/50	Giant clear cell acanthoma with excision	Left leg	Dome-shaped reddish plaque, 4 cm of diameter	Coiled vessels arranged in a string-like pattern on a whitish background	Acanthosis of the epidermis, with pale keratinocytes rich in glycogen (PAS-positive)	Excision	S. Cavicchini et al.
7	Female/6	Giant clear cell acanthoma with incisional skin biopsy	Right leg	50x45x3mm firm erythematous plaque coated with thin crusts	Not described	Acanthotic epidermis with clear and glycogen-containing epidermal cells with positivity for PAS	Carbon Dioxide Laser	Ching-Chi Chi et al.