

# Basal cell carcinoma developed from an epidermal cyst: A case report and review of the literature

Tomoka Harada, 1.2 Takeshi Fukumoto, 1 Hideki Shimizu, 2 Chikako Nishigori 1 1 Division of Dermatology, Department of Internal Related, Kobe University Graduate School of Medicine, Kobe; 2 Division of Dermatology, Sanda City Hospital, Sanda, Japan

## **Abstract**

Cutaneous epidermal cysts are common benign cysts derived from the epidermis or epithelium of hair follicles, and malignancy originating from epidermal cysts is uncommon. When a cutaneous epidermal cyst turns malignant, it is mostly squamous cell carcinoma, and basal cell carcinoma is rare.

We present the case of a 58-year-old man with basal cell carcinoma originating from an epidermal cyst on the buttocks. Histopathological analysis with hematoxylin-eosin (H&E) staining showed the presence of the cyst, the wall of which was partially replaced by a malignant tumor. Moreover, the cyst was filled with malignant tumor cells in some areas. The tumor cells were basaloid, and extended through the dermis down to the subcutaneous tissue in a solid pattern. Immunoperoxidase staining for Ber-EP4 was positive.

To our knowledge, there are 11 reported cases of BCC originating from epidermal cysts in English, and we reviewed these reports and examined potential trends. We estimate that some longstanding epidermal cysts may have the potential of malignant transformation, and chronic and repeated irritation might trigger malignancy from epidermal cysts. We emphasize that benign-looking cystic lesions showing progressive growth should be examined histopathologically.

### Introduction

Cutaneous epidermal cysts are common benign disorders derived from the epidermis or epithelium of hair follicles, and their malignant transformation is uncommon.<sup>1-9</sup> Bauers *et al.* reported that 2.2% of cases degenerate into malignant tumors; namely, 72 carcinomas were found in 3,300 cysts.<sup>1</sup> Squamous cell carcinoma (SCC) occurred in more than 90% of these malignant cases

and basal cell carcinoma (BCC) was identified in the remaining cases; this shows the rare incidence of BCC originating from cysts. In addition, Tanaka et al. described BCC as the second most common type of cancer originating from epidermal cysts, with an overall rate of approximately 0.1%. Herein, we present a rare case of BCC arising from an epidermal cyst on the buttocks. To our knowledge, only 11 such cases have been reported in English, and we reviewed them (Table 1).<sup>2-10</sup>

## **Case Report**

A 58-year-old man noticed a subcutaneous mass on his right buttocks that appeared 2 years before, and recently the lesion rapidly grew to a diameter of 3 cm within 2 months. As the mass ruptured, the patient visited the emergency department, and an open drainage was performed. After 1 week, he visited our hospital, and we noticed a subcutaneous induration on the right buttocks, with slight pigmentation (Figure 1a). Computed tomography imaging showed a subcutaneous well-demarcated oval-shaped mass located on the right buttocks, measuring 4×3 cm (Figure 1b) in size. Ultrasound examination showed a subcutaneous hypo-echoic mass (Figure 1c). The lesion presented non-homogeneous internal echo-brightness with enhanced posterior echo and slight blood flow signals (Figure 1c). An incisional biopsy was performed, and the histopathologic analysis with hematoxylin-eosin staining showed the presence of the cyst, the wall of which was partially replaced by malignant cells (Figure 1d). The overlying skin showed no remarkable changes. Moreover, the cyst was filled with malignant cells in some areas (Figure 1d, e, and g). The tumor cells were basaloid and extended through the dermis down to the subcutaneous tissue in a solid pattern (Figure 1d).

The cells in the rim of the tumor nests showed a palisading arrangement of the nuclei (Figure 1g) and the tumor cells were positive for Ber-EP4 staining (Figure 1f and h). Based on the histological findings, we diagnosed this tumor as a BCC originating from an epidermal cyst. A wide excision was performed on the fascia with 1 cm margins from the tumor, and there was no evidence of recurrence on examination after 2 years and 3 months.

## **Discussion and Conclusions**

Although BCC arising from epidermal

Correspondence: Takeshi Fukumoto, Division of Dermatology, Department of Internal Related, Kobe University Graduate School of Medicine, 7-5-1 Kusunoki-cho, Chuo-ku, Kobe 650-0017, Japan.

Tel.: +81783826134 - Fax: +81783826149. E-mail: fuku@med.kobe-u.ac.jp

Key words: Basal cell carcinoma, buttocks, cutaneous cyst, epidermal cyst, malignant transformation.

Contributions: The authors contributed equally.

Conflict of interest: The authors declare no potential conflict of interest.

Funding: None.

Consent to publication: The patient whose case is presented in this manuscript has given written informed consent to publish his case details.

Received for publication: 22 May 2021 Accepted for publication: 25 May 2021

This work is licensed under a Creative Commons Attribution-NonCommercial 4.0 International License (CC BY-NC 4.0).

©Copyright: the Author(s), 2021 Licensee PAGEPress, Italy Dermatology Reports 2021; 13:9273 doi:10.4081/dr.2021.9273

cyst is very rare and it may be difficult to suspect BCC from subcutaneous induration,1-9 benign-looking cystic lesions showing progressive growth should be examined histopathologically. A review of 12 similar cases revealed that eight cases (67%) were identified in locations other than the face, despite the fact that most BCCs are on the face. They were located in the shoulder, knee, neck, chest, back, and buttocks, which are susceptible to mechanical irritation and load. Thus, it is reasonable to speculate that these chronic and repeated irritations might trigger malignant transformation of cells in the wall of epidermal cysts.

Moreover, as suggested previously,<sup>3,5</sup> our review revealed an interesting trend, that is, long-term presence of an epidermal cyst before the development of BCC; this suggests that some longstanding epidermal cysts may be a risk of the development of malignant tumors. Further studies are needed to clarify the underlying pathomechanism; however, our report adds new information regarding this coexistence.





TT 1 1 011 1 1 0 11	C 111 1 1					
Table 1. Clinical findings	ot published cases a	and the present ca	se ot basal cel	II carcinoma	occurring in an	enidermal cyst.

Cas	se Ref.	Age	Gender	r Location	Size of tumor (mm)	Clinical description	Period	Tissue type
1	[2]	65	F	Shoulder	Unknown	Subcutaneous mass	Several years	Unknown
2	[3]	78	M	Upper eyelid	15x12 - 22x8	Nodular lesion	50 years	Solid
3	[7]	40	F	Chest	20-30	Subcutaneous nodule	years	Solid
4	[7]	31	M	Neck	Unknown	Nodular lesion	Unknown	Solid and adenoid
5	[4]	55	M	Back	20	Subcutaneous mass	20 years	Unknown
6	[5]	76	M	Knee	45x25	Subcutaneous mass	15 years	Solid and adenoid
7	[10]	72	F	Lower eyelid	3x2x1	Whitish nodule	2 months	Unknown
8	[8]	50	M	Shoulder	35	Subcutaneous mass	Long years	Nodulocystic
9	[6]	59	M	Back of neck	Unknown	Cystic lesion	Unknown	Superficial, nodular
10	[6]	55	M	Frontal region of hea	ad Unknown	Cystic lesion	Unknown	Unknown
11	[9]	46	F	Nose	10x10x8	Blackish mass	Unknown	Unknown
12	Present case	58	M	Buttocks	40x30	Subcutaneous mass	2 years	Solid

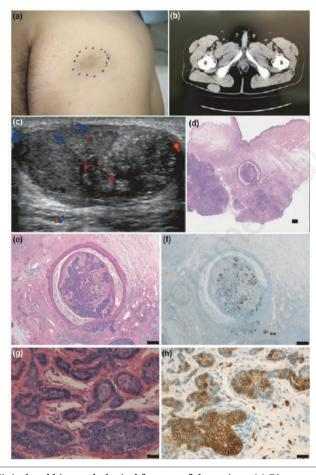

Figure 1. Clinical and histopathological features of the patient. (a) Pigmented lesion and subcutaneous induration on the right buttocks. (b) Computed tomography image of the axial section showing a subcutaneous mass on the right buttocks. (c) Ultrasound image showing a subcutaneous, non-homogeneous hypo-echoic mass with enhanced posterior echo and blood flow signals. (d, e) Histopathological analysis showing cysts in the dermis. The wall of the cyst was lined with stratified squamous epithelium exhibiting keratinization similar to the epidermis. The cyst was filled with horny material and malignant tumor, and the tumor extended through the dermis down to the subcutaneous tissue in a solid pattern. Hematoxylin and eosin (H&E) staining, scale bar = 600 µm [d], original magnification: ×20; scale bar = 500 µm. (g) The peripheral cell layer of the tumor nests showed a palisading arrangement of the nuclei and clefting artifact between the epithelium and the stroma. H&E staining, original magnification: ×400; scale bar = 20 µm. (h) Positive reaction for Ber-EP4 staining in tumor cells. Original magnification: ×400; scale bar = 20 µm.

### References

- Bauer BS, Lewis VL, Jr. Carcinoma arising in sebaceous and epidermoid cysts. Ann Plast Surg 1980;5:222-6.
- Delacretaz J. Keratotic basal-cell carcinoma arising from an epidermoid cyst. J Dermatol Surg Oncol 1977;3:310-1.
- Ikeda I, Ono T. Basal cell carcinoma originating from an epidermoid cyst. J Dermatol 1990;17:643-6.
- Dini M, Innocenti A, Romano GF. Basal cell carcinoma arising from epidermoid cyst: a case report. Dermatol Surg 2001;27:585-6.
- Tanaka M, Terui T, Sasai S et al. Basal cell carcinoma showing connections with epidermal cysts. J Eur Acad Dermatol Venereol 2003;17:581-2.
- 6. Udovenko O, Guo Y, Connelly T et al. Basal-Cell Carcinoma Occurring in Cutaneous Infundibular Cysts: Report of 2 Cases and Review of the Literature. Am J Dermatopathol 2015;37:635-8.
- Mehregan DA, al-Sabah HY, Mehregan AH. Basal cell epithelioma arising from epidermoid cyst. J Dermatol Surg Oncol 1994;20:405-6.
- Liau JL, Altamura D, Ratynska M et al. Basal cell carcinoma arising from an epidermal cyst: when a cyst is not a cyst. Case Rep Dermatol 2015;7:75-8.
- Terada T. Basal cell carcinoma arising from epidermal cyst. J Cutan Med Surg 2015;19:105-6.
- Jakobiec FA, Zakka FR, Hatton MP. Eyelid basal cell carcinoma developing in an epidermoid cyst: a previously unreported event. Ophthalmic Plast Reconstr Surg 2010;26:491-4.

